



DIABETIC FOOT

DEKA System:

Synchro FT and SmartXide² DOT/RF

General Description:

Female patient 66 years old with diabetic foot wound on right foot. She received a complete treatment with 7 Nd:YAG laser sessions, 2 CO₂ laser sessions and 21 carboxy therapy sessions.



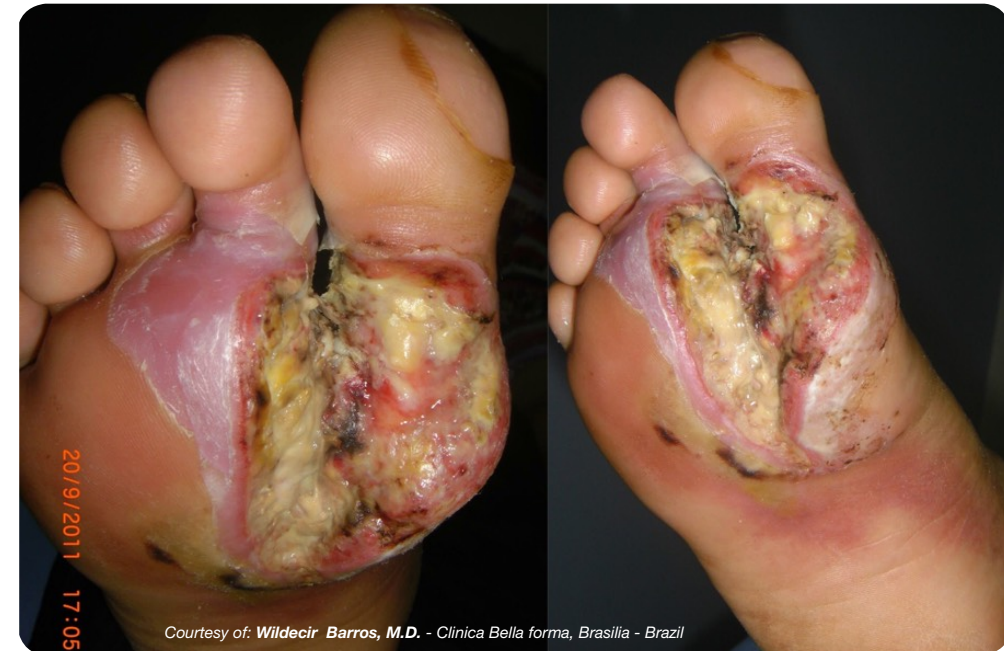

Before treatment



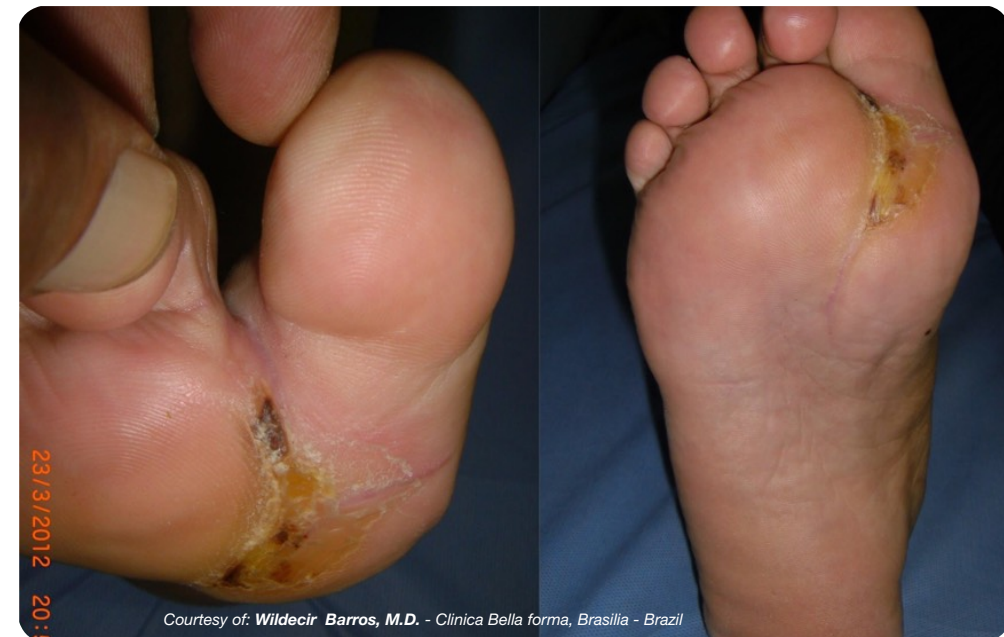

Foot condition after 6 months and 3 days of medical treatment.